



PATIENT

Tyler Grateful Dog
Haven

SPECIES

Canine

BREED

Mixed

SEX

MN

AGE

4 years

WEIGHT

60 #

INTERPRETED BY

Remo Lobetti, BVSc,
MMedVet (Med), PhD,
Dipl. ECVIM

IMAGING PERFORMED BY

Lara Wiseman, DVM

HOSPITAL NAME

Village Royale Animal
Clinic

REFERRING VET

INVOICE

303676

DATE

12/17/22

PRESENTING CLINICAL SIGNS

History: Anorexia, vomiting, lethargic.

Physical Examination: N/A.

Urinalysis: N/A.

CBC: N/A

Serum Biochemistry: N/A.

Radiographic Findings: N/A.

ULTRASONOGRAPHIC EXAMINATION OF THE ABDOMEN

Urinary System

Full urinary bladder with a normal thickness and appearance of the wall. Normal anechoic urine with no sediment or uroliths evident.

Normal trigone area, proximal urethra, and iliac blood vessels.

Normal iliac lymph nodes. Ureters not visualized.

Normal renal size (both 6.6 cm), echogenic appearance, cortico-medullary differentiation, pelvis, and capsule.

Reproductive System

Small hypoechogenic prostate (1.6 cm).

Adrenal Glands

Normal shape, echogenic appearance, position, and size. Left 0.53 cm, right 0.54 cm.

Spleen

Normal size and echogenic appearance. Smooth homogenous parenchyma, regular curvilinear capsule, and normal vasculature. No evidence of inflammatory, neoplastic, infarction, or infiltrative changes noted.

Liver

Normal size, echogenic appearance, portal markings, and regular curvilinear capsule. No nodules or masses evident. Full gall bladder containing normal anechoic bile. Normal thickness and echogenic appearance of the gall bladder wall. Normal bile duct (0.2 cm).



PATIENT

Tyler Grateful Dog
Haven

SPECIES

Canine

BREED

Mixed

SEX

MN

AGE

4 years

WEIGHT

60 #

INTERPRETED BY

Remo Lobetti, BVSc,
MMedVet (Med), PhD,
Dipl. ECVIM

IMAGING PERFORMED BY

Lara Wiseman, DVM

HOSPITAL NAME

Village Royale Animal
Clinic

REFERRING VET

INVOICE

303676

DATE

12/17/22

Gastrointestinal

Normal appearance of the gastro-esophageal junction, stomach, duodenum, small intestine, ileo-cecal junction, and colon with no loss of layering, normal wall thickness (stomach 0.3 cm, duodenum 0.54 cm) and peristaltic activity, and no distension of the lumen. Ingesta within the stomach. Curvilinear shadowing foreign body (6 cm) in the mid-jejunum with mild dilation of the lumen and thickening of the intestinal wall proximal to the foreign body and an empty appearance of the intestines distal to the foreign body. Hyperechogenic appearance of the mesentery in the region of the foreign body.

Pancreas

Normal size (right 1.2 cm) and echogenic appearance. Regular capsule. Normal echogenic appearance of the mesentery and fat surrounding the pancreas.

Free Abdomen

Mesenteric lymphadenomegaly (1.8 x 3.5 cm) with normal shape and echogenic appearance.
No ascites.

ULTRASONOGRAPHIC FINDINGS

Primary findings:

- Intestinal foreign body.
- Mesenteric lymphadenomegaly.

Secondary findings:

- None.

INTERPRETATION OF THE FINDINGS & FURTHER RECOMMENDATIONS IMAGES

The most likely etiology for the lymph nodes would be reactive secondary to the intestinal foreign body, with lymphadenitis and neoplasia unlikely differential diagnoses.

Further assessment/therapy would be a laparotomy.



PATIENT

Tyler Grateful Dog
Haven

SPECIES

Canine

BREED

Mixed

SEX

MN

AGE

4 years

WEIGHT

60 #

IMAGES

Jejunum



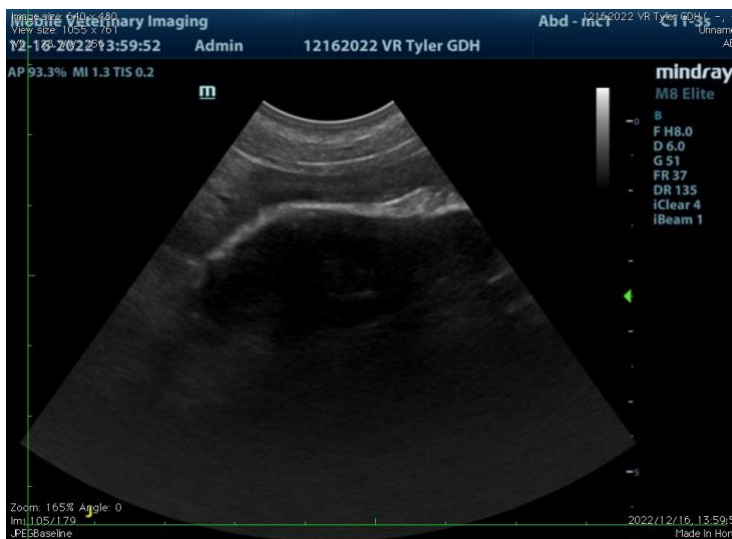

Mesenteric lymph node



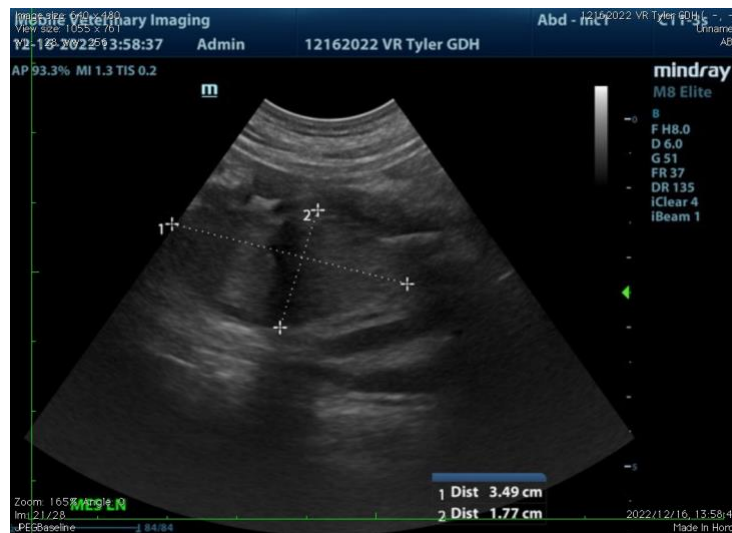

INTERPRETED BY

Remo Lobetti, BVSc,
MMedVet (Med), PhD,
Dipl. ECVIM

IMAGING PERFORMED BY

Lara Wiseman, DVM

HOSPITAL NAME

Village Royale Animal
Clinic

REFERRING VET

INVOICE

303676

DATE

12/17/22

The information and recommendations provided are based on the images presented by the referring veterinarian. No evaluation can be communicated regarding pathology that was not visible in the image/video clips provided.

Thank you for this referral. If the clinical or image interpretation does not parallel your findings or if I can be of any further assistance please contact me.

Remo Lobetti, BVSc, MMedVet (Med), PhD, Dipl. ECVIM (Internal Medicine)
rlobetti@mweb.co.za